

An Unexpected Cause of Trauma-related Myocardial Infarction: Multimodality Assessment of Right Coronary Artery Dissection

Dear Editor,

Blunt cardiac injury refers to injury sustained due to blunt trauma to the heart. It encompasses a spectrum of pathologies ranging from myocardial contusion; myocardial, pericardial and valvular rupture/aneurysm to coronary artery injuries (dissection, thrombosis or rupture). The clinical manifestations range from clinically silent, transient arrhythmias, to acute myocardial infarction (AMI) and sudden cardiac death. The true incidence of blunt chest injury is unknown as reported rates vary greatly in the literature, ranging between 8% and 71%.¹

Case Report

A 28-year-old male cyclist sustained blunt chest injury during a road traffic accident. Apart from transient loss of consciousness during the accident, he remained haemodynamically stable thereafter.

The electrocardiograph (ECG) (Fig. 1) showed Q waves and 2 mm ST elevation in leads II, III and aVF (inferior leads) with reciprocal ST depression in leads I and aVL (lateral leads), suspicious for an inferior myocardial infarction. Another ECG performed 30 minutes later showed persistent Q waves in the inferior leads but interval resolution of ST elevation in the inferior and lateral leads. A contrast-enhanced

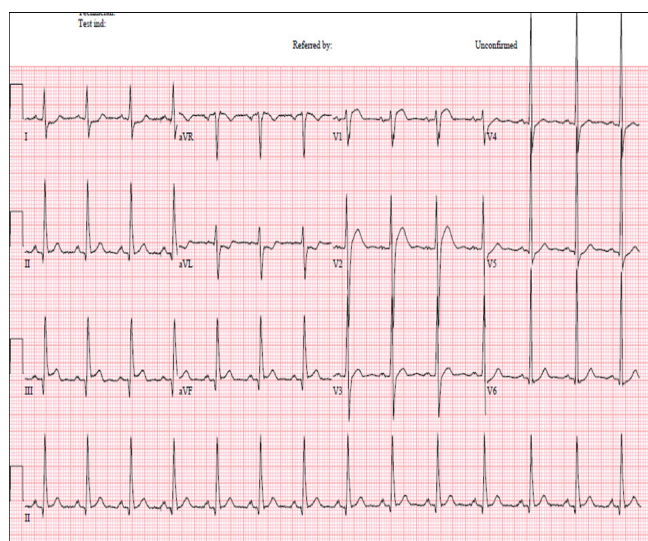

Fig. 1. A 12-lead ECG showed 2 mm ST elevation in leads II, III and aVF with reciprocal ST depression in leads I and aVL, suspicious for an inferior myocardial infarction.

non-cardiac-gated thoracic computed tomography (CT) scan showed fractures of the upper ribs and right transverse process of the 7th cervical vertebra, small mediastinal haematoma, lung contusions and bilateral pneumothoraces. The troponin I increased from 10 ng/dL to >72,000 ng/dL (normal range 0-39 ng/dL). Subsequent serial ECGs revealed T wave inversion in leads III, aVF and V1, suggestive of an evolving subendocardial myocardial infarction.

Transthoracic echocardiogram showed inferoseptal and inferior regional wall motion abnormality. No pericardial effusion was detected (Fig. 2). Retrospectively, subendocardial hypoenhancement of the inferoseptal and inferior wall of the left ventricle was seen in the initial thoracic CT scan (Fig. 3). This was in keeping with myocardial infarction in the right coronary artery (RCA)

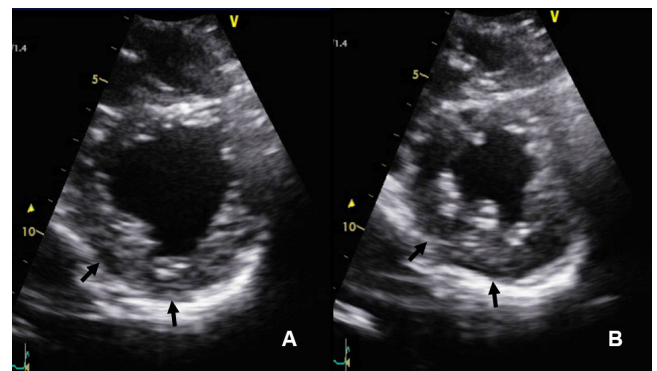

Fig. 2. Short axis images from echocardiogram in ventricular diastole (image A) and systole (image B) showed regional wall motion abnormality in the inferoseptal and inferior wall (arrows). No pericardial effusion was detected.

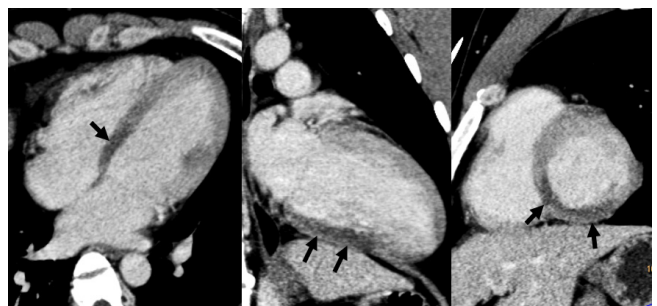

Fig. 3. Multiplanar reformats of the non-cardiac gated CT thorax images in the 4-chamber, 2-chamber and short axis views of the heart showed extensive subendocardial hypoenhancement involving the inferoseptal and inferior wall of the left ventricle (arrows), in keeping with myocardial infarction in the RCA territory.

territory. Since the patient remained well without any signs and symptoms to suggest an AMI, an initial diagnosis of cardiac contusion was made.

The patient was managed conservatively but 5 days following admission, the cardiovascular magnetic resonance imaging (CMR) (Fig. 4) showed features of acute myocardial infarction in the RCA territory. Late gadolinium enhancement (LGE) images showed LGE at the basal and mid-cavity inferoseptal and inferior left ventricular wall (RCA territory). The early gadolinium enhancement images showed subendocardial hypointense foci in the above myocardial segments, indicative of microvascular obstruction (no reflow phenomenon). There was moderate to severe hypokinesia in the same segments on the cine gradient echo images.

CT coronary angiogram (CTCA) (Fig. 5) showed proximal RCA dissection with the true lumen being compressed by the false lumen. As there was good distal runoff in the RCA

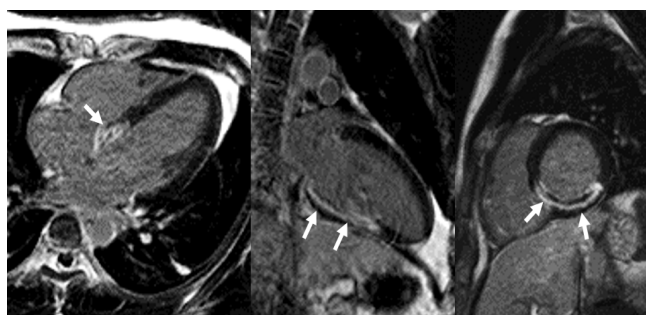

Fig. 4. Corresponding 4-chamber, 2-chamber and short axis late gadolinium CMR images showed LGE in the basal to mid cavity inferoseptal and inferior wall of the left ventricle (arrows), corresponding to the findings on the initial non-cardiac-gated thoracic CT scan. Subendocardial foci of hypointensity within the RCA territory myocardial infarction is in keeping with no reflow phenomenon, also known as microvascular obstruction.

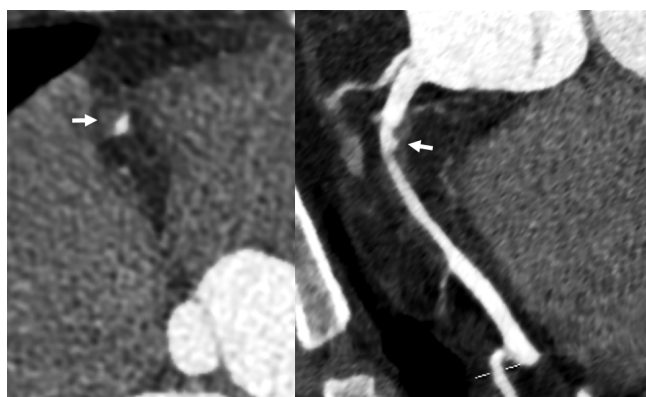

Fig. 5. Multiplanar reformatted images of the RCA from a 3rd generation dual-source CT coronary angiogram study 5 days after the trauma showed irregular severe luminal narrowing of the true lumen of the proximal RCA secondary to mass effect from the false lumen (arrows), in keeping with a dissection. A small outpouching of contrast proximally was suspicious for an intimal tear. There was good distal run-off with contrast present in the mid and distal RCA.

and the patient remained asymptomatic, no invasive imaging or intervention was performed. The patient was treated medically with a plan to return for follow-up assessment and imaging.

Discussion

The sequelae from blunt chest injury can vary from a simple arrhythmia to myocardial rupture. Coronary artery dissections are exceedingly rare in the clinical context of blunt chest injury. Autopsy studies of blunt chest trauma have revealed that injuries to the heart and coronary arteries are present in 20% and less than 2% of the study cohort respectively.² The mortality rate is high—ranging from 13.8% to 43.1%³—and is dependent on the severity of blunt chest injury assessed using the abbreviated injury score.

Traumatic coronary artery dissections are exceedingly rare. The most frequently injured vessel is the left anterior descending artery (71.4%) followed by the RCA (19%), left main coronary artery (6.4%) and left circumflex artery (3.2%).⁴ The pathogenesis of acute AMI following trauma-induced coronary artery dissection is unclear, but shearing forces during the traumatic episode may produce a small intimal tear which subsequently initiates the process of thrombus formation.

Clinical manifestations of coronary dissection and cardiac contusion are variable and often overlap. It is often difficult to establish an accurate diagnosis because chest pain can be overshadowed by concomitant injuries. We recommend that patients with i) ECG changes suggestive of ongoing myocardial ischaemia, such as evolving and focal myocardial infarction, ii) unresolving or worsening chest pain, iii) persistent elevation or rising troponin I and; iv) worsening cardiogenic shock should undergo further non-invasive cardiac imaging such as CMR or CTCA.

There are no specific recommendations regarding the choice of advanced cardiac imaging modalities for assessing blunt chest injury currently.⁵ With the widespread availability of multi-detector CT scanners, CTCA can now be easily performed for diagnostic imaging in patients with significant trauma and cardiac injury. It is fast, non-invasive and provides good quantitative and qualitative assessment of the coronary arteries and aortic root. CTCA can accurately identify the location and extent of coronary injury and differentiate between plaque rupture, thrombus, dissection or external compression.⁶ This negates the potential risks of catheter-related injury, including propagation of the coronary artery dissection. Although CTCA exposes the patient to ionising radiation, the radiation dose can be as low as below 1 millisievert (mSv) (equivalent to less than 50 chest x-rays) using the latest CT scanners.⁷ CMR is a useful complementary non-ionising imaging modality, which can distinguish myocardial infarction from myocardial contusion.

The management of coronary artery dissection from blunt chest injury remains controversial because of their rare occurrence. Percutaneous coronary intervention, coronary artery bypass grafting, thrombolysis and conservative medical treatment in the setting of AMI associated with blunt chest injury, have all been reported with good clinical outcomes.⁸⁻⁹ Our patient was managed medically with good clinical recovery.

Conclusion

AMI secondary to coronary artery dissection is a rare complication from blunt chest injury, but it carries high morbidity and mortality. Vigilance and a high index of suspicion are necessary when managing patients with blunt chest injury. Timely intervention may be vital for myocardial recovery and prevention of further progression of coronary artery dissection. CTCA should be utilised as a form of non-invasive imaging during the investigation of blunt chest injury in the appropriate clinical context. We propose that in haemodynamically stable patients with a high clinical suspicion of cardiac injury, CTCA should be performed.

REFERENCES

1. Parr MJ. Blunt cardiac injury. *Minerva Anesthesiol* 2004;70:201-5.
2. Pretre R, Chilcott M. Blunt trauma to the heart and great vessels. *N Engl J Med* 1997;336:626-32.
3. Hanschen M, Kanz KG, Kirchhoff C, Khalil PN, Wierer M, Van Griensven M, et al. Blunt cardiac injury in the severely injured – a retrospective multicentre study. *Plos One* 2015;10:e0131362.
4. Christensen MD, Nielsen PE, Sleight P. Prior blunt chest trauma may be a cause of single vessel coronary disease; hypothesis and review. *Int J Cardiol* 2006;108:1-5.
5. Clancy K, Velopoulos C, Bilaniuk JW, Collier O, Crowley W, Kurek S, et al. Screening for blunt cardiac injury: an Eastern Association for the Surgery of Trauma practice management guideline. *J Trauma Acute Care Surg* 2012;73:S301-6.
6. Malbranque G, Serfaty JM, Himbert D, Stegi PG, Laissy JP. Myocardial infarction after blunt chest trauma: usefulness of cardiac ECG-gated CT and MRI for positive and aetiological diagnosis. *Emerg Radiol* 2011;18:271-4.
7. Halliburton SS, Abbata S, Chen MY, Gentry R, Mahesh M, Raff GL, et al. SCCT guidelines on radiation dose and dose-optimization strategies in cardiovascular CT. *J Cardiovasc Comput Tomogr* 2011;5:198-224.
8. Ucar FM, Sen F, Karamanlioglu M, Cagli K. Airbag inflation-related left main coronary artery dissection, localized aortic dissection and aortic valve dehiscence in a patient with previous coronary artery surgery. *Int J Cardiol* 2014;173:118-9.
9. Keresztesi AA, Asofie G, Jung H. Traumatic coronary dissection: case presentation and literature review. *Journal of Interdisciplinary Medicine* 2016;1:282-6.

Pei Ing Ngam, ¹MBBS, FRCR, Ching Ching Ong, ¹MBBS, FRCR, Christopher CY Koo, ²MBBS, MRCP, Poay Huan Loh, ²MB BCH, BMedSc (Hon), MRCP, Lynette MA Loo, ³MBBS, FRCSEd, Lynette LS Teo, ¹MBChB, FRCR

¹Department of Diagnostic Imaging, National University Hospital, Singapore

²Department of Cardiology, National University Heart Centre, Singapore

³Department of Surgery, National University Hospital, Singapore

Address for Correspondence: Dr Lynette Teo Li San, Department of Diagnostic Imaging, National University Hospital, 5 Lower Kent Ridge Road, Singapore 119074.

Email: lynette_ls_teo@nuhs.edu.sg