Fig. 2. Sample photo documentation of anatomical landmarks.



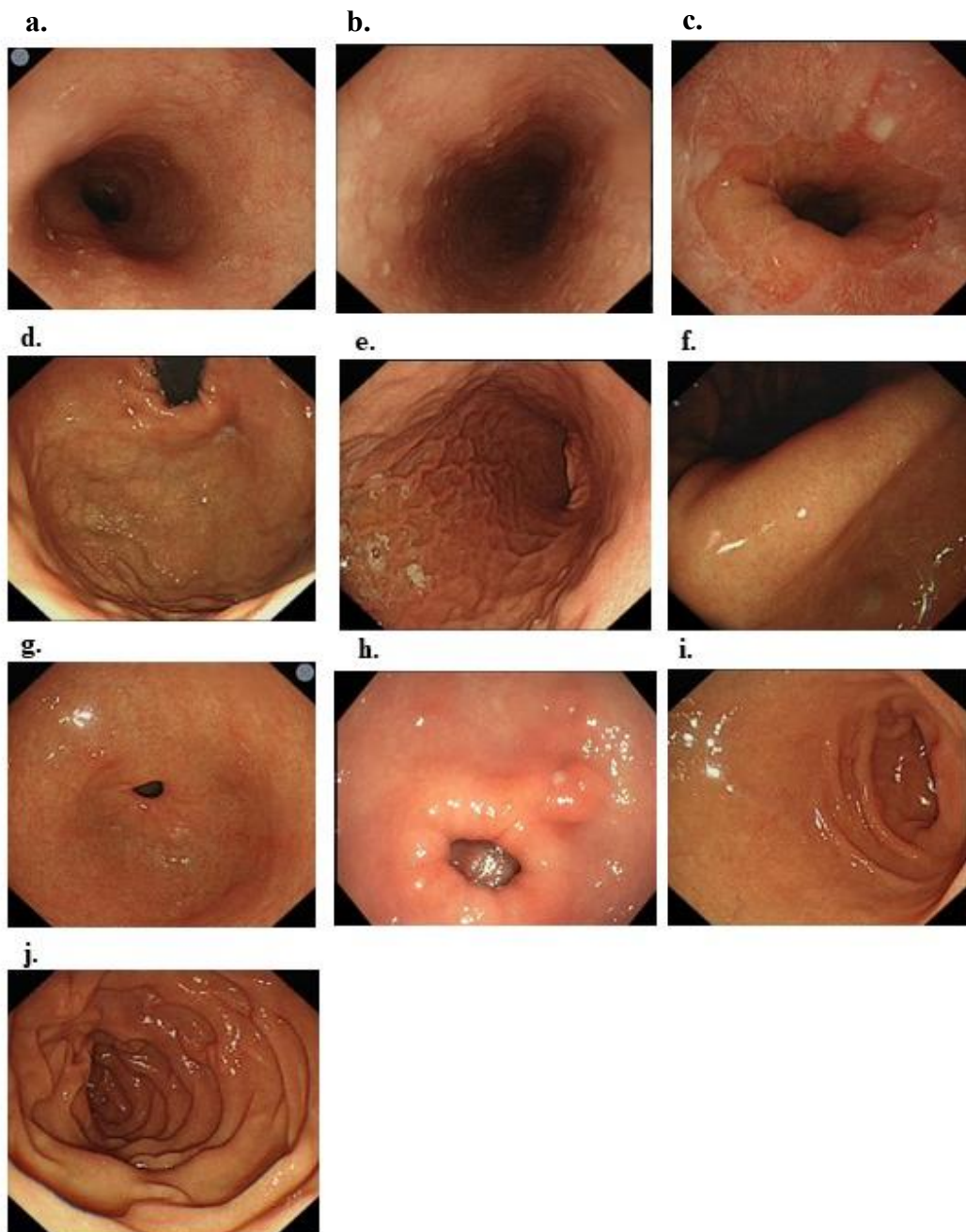

(A) proximal/mid oesophagus; (B) distal oesophagus; (C) gastro-oesophageal junction; (D) fundus; (E) body; (F) incisura; (G) antrum; (H) pylorus; (I) duodenal bulb; (J) duodenum second portion